Research Journal of Pharmacognosy (RJP) 5(3), 2018: 57-68 Received: 24 Dec 2017 Accepted: 25 Feb 2018 Published online: 23 June 2018 DOI: 10.22127/rjp.2018.64878



Hematoprotective and Nephroprotective Effects of *Achillea millefolium* Aqueous Extract in Diabetic Mice

Mohammad Mahdi Zangeneh^{1,2*}

¹Department of Clinical Sciences, Faculty of Veterinary Medicine, Razi University, Kermanshah, Iran. ²Pharmaceutical Sciences Research Center, Faculty of Pharmacy, Kermanshah University of Medical Sciences, Kermanshah, Iran.

Abstract

Background and objectives: Achillea millefolium has been used in medicine as an anti-fungal, antibacterial and antioxidant agent. The present study was carried out to assess the hematoprotective and nephroprotective activities of Achillea millefolium aqueous extract (AMAE) in diabetic mice. Methods: Seventy mice were used and diabetes was experimentally induced by intraperitoneal injection of streptozotocin (STZ) (60 mg/kg) in 60 mice. The mice with serum glucose level>250 mg/dL were considered diabetic. After three days, they were divided randomly into 7 groups. Group 1 and 2 were non-diabetic and untreated diabetic controls, respectively. Group 3 received 30 mg/kg glibenclamide orally. Groups 4, 5, 6 and 7 were given 10, 30, 90 and 270 mg/kg of AMAE, respectively for 20 days orally. At 20th day, the mice were dissected, and the blood and kidney samples were collected for hematological and pathological parameters analysis. Results: Daily treatment of diabetic mice with 10, 30, 90 and 270 mg/kg doses of AMAE at all doses especially 90 and 270 mg/kg significantly declined blood glucose, creatinine and urea levels and improved RBC (Red blood cell), platelet and WBC (White blood cell) parameters, compared to the untreated diabetic control. Also kidney of the treated diabetic mice with AMAE at all doses especially 270 mg/kg indicated significant improvement of the renal tissue compared to the untreated diabetic mice. Conclusion: The present research demonstrated the hypoglycemic properties of AMAE, offering to be suggested as an anti-diabetic supplement.

Keywords: Achillea millefolium; aqueous extract; hematoprotective effects; nephroprotective effects

Citation: Zangeneh MM. Hematoprotective and nephroprotective effects of *Achillea millefolium* aqueous extract in diabetic mice. Res J Pharmacogn. 2018; 5(3): 57-68

Introduction

Diabetes mellitus is one of the common metabolic disorders with micro-and macrovascular complications that result in notable morbidity and mortality. It is considered as one of the five leading causes of death in the world [1,2]. Diabetes patients are five times more likely than non-diabetic patients to develop severe chronic leg ischemia, leading to foot ulceration and amputation most of the times [3]. Also in diabetic patients, hematological parameters such as hemoglobin, hematocrit and plasma proteins are often disturbed [4]. This resultant disturbance may be a risk factor for progression of retinal failure in diabetic retinopathy and renal failure in diabetic nephropathy [4]. Also some studies have revealed that in diabetes, the decrease of proximal and distal cell capacity, glomerular hyperfiltration and renal hypertrophy could be reversed by insulin treatment [5,6].

In modern medicine no satisfactory effective therapy is still available to cure diabetes mellitus [2]. There is increasing demand by patients to use natural products with anti-diabetic properties due to side effects associated with the use of insulin

^{*}Corresponding author: Zangeneh.mahdi@stu.razi.ac.ir

^{© 2018.} Open access. This article is distributed under the terms of the Creative Commons Attribution 4.0 International License (https://creativecommons.org/licenses/by-nc/4.0/)

and oral hypoglycemic agents [1,2]. In previous studies hypoglycemic properties of medicinal plant (without any side effect) such as Securigera Securidaca, Satureja khuzistanica, Plantago ovate, Opuntia streptacantha, Trigonella foenum graecum, Thea sinensis, Vaccinum arctostaphylos, Silybum morianum, Ipomoea betatas, Silybum marianum, Ocimum sanctum, Ginkgo biloba, Cuminum cyminum, Citrullus colocynthis, Allium sativum and Citrullus colocynthis have been reported [7-10].

Iran has a rich flora that is widely distributed throughout the country [11-15]. In Iranian traditional medicine, herbal medicines have been the basis for prevention and cure of diabetic diseases [16,17]. One of the most important herbal medicines, which is widely consumed in Iranian traditional medicine for the treatment of diabetes is Achillea millefolium L. from Asterales Asteraceae family [18]. Achillea millefolium is native to temperate regions of the northern hemisphere in Asia, Europe, and North America [18]. It has been introduced as a feed for livestock in places like New Zealand and Australia. However, it is a weed in those places and sometimes also in its native regions. A. millefolium contains isovaleric acid, salicylic acid, asparagin, sterols, flavonoids, bitters, tannins, and coumarins [19]. It is one of the edible plants which has generated a lot of interest throughout human history as a medicinal plant. Several extracts of this plant have traditionally been used to treat gastric ulcer, parasitic, fungal, viral, and bacterial diseases [20]. Internally, it is used for loss of appetite and dyspepsia. Externally, it is used as a sitz bath for female disorders [21]. In rare cases, A. millefolium can cause severe allergic skin rashes; prolonged use can increase the skin's photosensitivity. This can be triggered initially when wet skin comes into contact with cut grass and yarrow together [22].

In comparison to many other pharmaceuticalindustrial plants, there is very little data about hypoglycemic properties of AM; therefore, the present study was designed to investigate the hypoglycemic effects of AM aqueous extract (AMAE) in streptozotocin (STZ)-induced toxicity through hematological and histopathological assessment.

Material and Methods Ethical considerations

All animal procedures were approved by standards of Payame Noor University of

Kermanshah (No. 01/Z/G 1395/12/01) on Humane Care and Use of Laboratory Animals, in accordance with the Research Ethics Committee of the Ministry of Health and Medical Education in Iran (adopted on April 17, 2006), based on the Helsinki Protocol (Helsinki, Finland, 1975).

Plant collection

Achillea millefolium at maturity was collected Kerman, Iran during July 2017. The plant was identified by the herbarium of the Research Center of the Faculty of Agriculture, Kerman, Iran (Herbarium number KF1111).

Extraction

The leaves of the plant were shade-dried for one week. The dried aerial parts of the plant were ground and about 150 g of the obtained powder was extracted with 1500 mL distilled water for 2 h at 40 °C by continuous shaking. The extract was left for 24 h at room temperature; it was then filtered through Whatman paper No. 2. The extract was concentrated using a rotary evaporator and was lyophilized afterward.

Induction of diabetes

Seventy male Balb/c mice weighing between 38-40 g were procured from laboratory animal center of Kermanshah University of Medical Sciences, Kermanshah, Iran. The animals were housed in an air-conditioned room $(22\pm2 \text{ °C})$ with 12 h light/dark cycle and had free access to standard pellet diet and water. Diabetes was induced by a single intraperitoneal (i.p.) administration of streptozotocin (STZ) (60 mg/kg.bw). Fasting blood glucose (FBG) level was assessed every day by Easy Gluco glucometer (Ames, Korea). The blood glucose level higher than 250 mg/dL was considered diabetic.

Experimental design

The mice were divided into seven following groups (n=10):

(I) Control group (C): which received 200 μ L normal saline orally.

(II) Untreated-diabetic group (UD).

(III) Treated diabetic mice which received 30 mg/kg glibenclamide for 20 days (G).

(IV) Treated diabetic mice which received 10 mg/kg of the AMAE for 20 days (AMAE 10).

(V) Treated diabetic mice which received 30 mg/kg of the AMAE for 20 days (AMAE 30).

(VI) Treated diabetic mice which received 90 mg/kg of the AMAE for 20 days (AMAE 90).

(VII) Treated diabetic mice which received 270 mg/kg of the AMAE for 20 days (AMAE 270) [10,23].

Blood sampling and determination of biochemical parameters

Blood samples were obtained at days 0, 7, 13 and 20 from the tail vein in routine tubes to assess the blood glucose level by Easy Gluco glucometer (Ames, Korea). At the end of the day 20 of treatment, the animals of all groups were euthanized by xylazine (5 mg/kg) and ketamine HCl (40 mg/kg). Blood samples were drawn immediately from the animals' heart and inserted in plasma and serum tube. To separate the serum, the samples were centrifuged at 10,000 rpm for 15 min. Creatinine and urea levels were evaluated in the serum [7,9].

Determination of hematological parameters

Blood samples collected in EDTA bottles were analyzed for hematological parameters using a hematology analyzer (Mindray Auto Hematology Analyzer, BC-5200, USA) following the manufacturer's instructions. The parameters analyzed included red blood cell count (RBC), hemoglobin (Hb), packed cell volume (PCV), corpuscular volume mean (MCV), mean corpuscular hemoglobin (MCH), mean corpuscular hemoglobin concentration (MCHC), platelets and white blood cell count (WBC) and the differentials and platelets [10].

Histopathological evaluation

Appropriate tissue samples were collected from the kidney at the end of the 20^{th} day of the treatment and were then fixed in 10 % neutral buffered formalin, embedded in paraffin, sectioned at 5 µm thickness, and stained with hematoxylin-eosin staining for light microscopic examination. The sections were qualitatively (morphologically) evaluated.

Statistical analysis

All data were expressed as mean and standard deviation. Statistical comparison between group means was done by one-way ANOVA followed by Duncan's post-hoc test. $P \le 0.05$ was considered significant.

Results and Discussion

Diabetes is now recognized as one of the major killing diseases and a leading cause of death, claiming many lives world over. Oral hypoglycemic chemical drugs have been commonly used in the management of the disease, although they have serious side effects [24]. Consequently, attention has been focused on the use of herbal remedies believed to be safer and devoid of serious side effects as alternatives in the treatment of diabetes [7-10].

In the present study, diabetes was induced in all mice by single intraperitoneal injection of 60 mg/kg of STZ. At this dose STZ partially destroys the beta cells of islets of Langerhans, nephron, hepatocytes and RBC resulting in inexpressive insulin secretion causing type 2 nephrotoxicity, diabetes. hepatotoxicity, hematotoxicity and hypercholesterolemia [9,10]. It destroys nephron through several mechanisms including production of reactive oxygen species (ROS) [25], activation of pancreatic NF-k β [26] and induction of pronounced immune and inflammatory responses [27]. It has been suggested that overproduction of free radical NO under the influence of STZ may play a crucial role in destruction of the β -cells during the development of diabetes mellitus [28].

The effect of AMAE on the fasting blood glucose in the diabetic mice has been shown in figure 1. There was no significant change in the blood glucose level of normal control mice throughout the study. The blood glucose levels of untreated diabetic mice increased to approximately 560% $(p \le 0.05)$ of control mice in a time-dependent manner. Also AMAE at all doses especially 90 and 270 apparently decreased serum glucose levels in diabetic compared to untreated diabetic mice which seems to offer that AMAE had the capacity to decrease the risk of other complications associated with people suffering with diabetes and hence could be used as a hypoglycemic agent. The difference between all doses of AMAE was significant ($p \le 0.05$) at 7, 13 and 20 days. The AMAE showed the most effects on days 20th day of the experiment. In similar studies it has been indicated AM has antidiabetic potential [29]. It has been demonstrated that AM extract has caused a significant decrease in IL -1ß and iNOS genes mRNA expression, which can combat the cytotoxic effect of STZ on pancreatic β -cells that was reflected in higher insulin level associated with lower glucose level and higher body weight of diabetic rats that received the extract compared to the control diabetic group [23]. The effect of the AMAE on the creatinine and urea in the diabetic mice has been shown in figure 2.

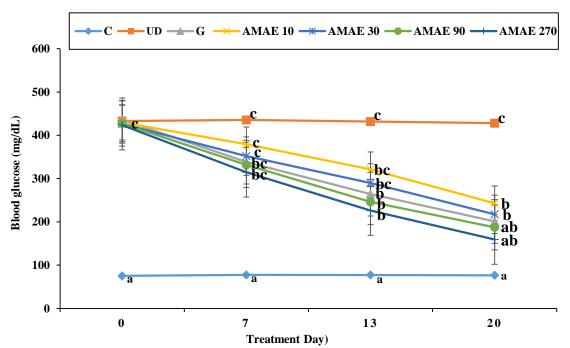

Figure 1. Blood glucose levels on different days in experimental groups. C (control); UD (untreated diabetic); G (glibenclamide treated); AMAE 10 (treated diabetics with 10 mg/kg of *Achillea millefolium* aqueous extract); AMAE 30 (treated diabetics with 30 mg/kg of *Achillea millefolium* aqueous extract); AMAE 90 (treated diabetics with 90 mg/kg of *Achillea millefolium* aqueous extract); AMAE 270 (treated diabetics with 270 mg/kg of *Achillea millefolium* aqueous extract); non-identical letters indicate a significant difference between the groups ($p \le 0.05$).

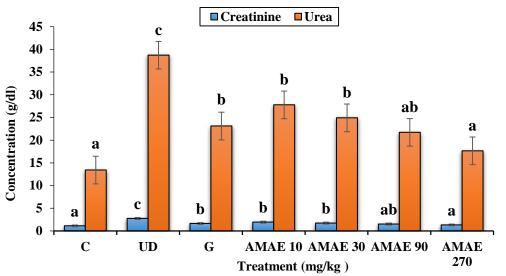

Figure 2. Creatinine and urea levels in experimental groups. C (control); UD (untreated diabetic); G (glibenclamide treated); AMAE 10 (treated diabetics with 10 mg/kg of *Achillea millefolium* aqueous extract); AMAE 30 (treated diabetics with 30 mg/kg of *Achillea millefolium* aqueous extract); AMAE 90 (treated diabetics with 90 mg/kg of *Achillea millefolium* aqueous extract); AMAE 270 (treated diabetics with 270 mg/kg of *Achillea millefolium* aqueous extract); Cr (Creatinine); U (Urea); non-identical letters indicate a significant difference between the groups (p ≤ 0.05).

The levels of these parameters significantly $(p \le 0.05)$ increased in untreated diabetic mice. Treatment with AMAE at all doses especially 90 and 270 doses significantly $(p \le 0.05)$ decreased the levels of creatinine and urea, compared to the untreated diabetic mice. Also, a study has shown that due to antioxidant components in most herbal extracts, the levels of creatinine and urea had decreased in the serum [12]. Achillea millefolium is rich of antioxidant components such as eucalyptol, camphor, α -terpineol, β -pinene, and borneol [23] so it reduced the levels of creatinine and urea in diabetic mice. Alteration in various hematological parameters and the immune system during the course of diabetes have been reported [30]. Anemia has been noted to be a common pathophysiological feature and a complication of diabetes mellitus [31]. Diabetes-associated anemia is reported to be due to the increased non-enzymatic glycosylation of RBC membrane proteins which correlates with hyperglycemia [32].

Oxidation of these membrane proteins in the chronic hyperglycemia presence of in uncontrolled diabetes mellitus increases the production of lipid peroxides, leading to hemolysis of RBC [33]. The decrease in the RBC and its indices following treatment with diabetogenic agent in experimental diabetes is an indication of reduced and abnormal erythropoiesis. This observation is consistent with earlier reports [34] but differs from the report of some others [35,36]. Although the RBC membrane lipid peroxide level in diabetic mice was not measured in this study, other RBC parameters such as Hb, PCV, MCV, MCH, and MCHC were measured so as to investigate the effect of AMAE on the anemic status of STZinduced diabetic mice. The levels of RBC, MCV, Hb, MCH and MCHC and percent of PCV significantly ($p \le 0.05$) decreased in untreated

diabetic mice. Treatment with AMAE at all doses especially 90 and 270 significantly ($p \le 0.05$) increased the levels of these parameters, compared to the untreated diabetic mice (figure 3-7). There is a report that platelet count was significantly higher among diabetics compared to non-diabetics and a positive correlation between platelet count and poor glycemic control exists [37]. Raised platelet values are commonly observed in inflammatory and infectious diseases [38] and are considered as an acute phase reaction to infection or inflammation, as is the case with STZ-induced diabetogenesis caused by free radicals [39]. In the present study, the number of platelet significantly $(p \le 0.05)$ increased in untreated diabetic mice. Treatment with AMAE at all doses significantly ($p \le 0.05$) decreased platelet number, compared to the untreated diabetic mice (figure 8).

WBC serves as a scavenger that removes foreign substances. The number of WBC is known to rise as a body defense mechanism in response to toxic environment [40]. Changes in WBC have been with insulin associated resistance and cardiovascular complications [41]. Leukocytosis is reported to be associated with insulin resistance, type 2 diabetes mellitus, stroke and diabetes induced macro and microangiopathy [42]. The result of this study demonstrated that WBC and eosinophils and basophils significantly $(p \le 0.05)$ increased in untreated diabetic mice. Also, lymphocytes and monocytes significantly $(p \le 0.05)$ decreased in untreated diabetic mice.

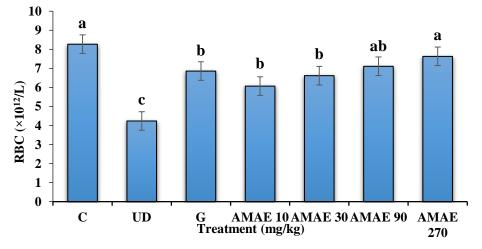

Figure 3. RBC count in of the experimental groups. C (control); UD (untreated diabetic); G (glibenclamide treated); AMAE 10 (treated diabetics with 10 mg/kg of *Achillea millefolium* aqueous extract); AMAE 30 (treated diabetics with 30 mg/kg of *Achillea millefolium* aqueous extract); AMAE 90 (treated diabetics with 90 mg/kg of *Achillea millefolium* aqueous extract); AMAE 270 (treated diabetics with 270 mg/kg of *Achillea millefolium* aqueous extract); RBC (red blood cell); non-identical letters indicate a

significant difference between the groups (p ≤ 0.05).

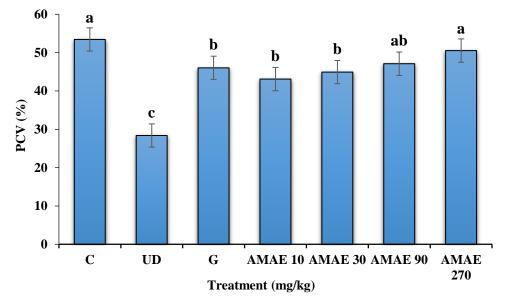

Figure 4. PCV percent in experimental groups. C (control); UD (untreated diabetic); G (glibenclamide treated); AMAE 10 (treated diabetics with 10 mg/kg of *Achillea millefolium* aqueous extract); AMAE 30 (treated diabetics with 30 mg/kg of *Achillea millefolium* aqueous extract); AMAE 90 (treated diabetics with 90 mg/kg of *Achillea millefolium* aqueous extract); AMAE 270 (treated diabetics with 270 mg/kg of *Achillea millefolium* aqueous extract); PCV (packed cell volume); Non-identical letters

indicate a significant difference between the groups ($p \le 0.05$).

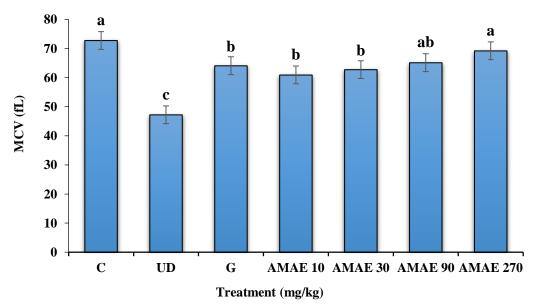

Figure 5. MCV in of the experimental groups. C (control); UD (untreated diabetic); G (glibenclamide treated); AMAE 10 (treated diabetics with 10 mg/kg of *Achillea millefolium* aqueous extract); AMAE 30 (treated diabetics with 30 mg/kg of *Achillea millefolium* aqueous extract); AMAE 90 (treated diabetics with 90 mg/kg of *Achillea millefolium* aqueous extract); AMAE 270 (treated diabetics with 270 mg/kg of *Achillea millefolium* aqueous extract); MCV (mean corpuscular volume); Non-identical

letters indicate a significant difference between the groups ($p \le 0.05$).

Treatment with AMAE at all doses significantly $(p \le 0.05)$ decreased WBC and eosinophils and basophils and increased lymphocytes and monocytes compared to the untreated diabetic

mice. This may have been as a result of the ability of the extracts to restore insulin sensitivity and reduce oxidative stress within the blood cells [35,42]. No significant changes occurred in the

neutrophils of all of the experimental groups (figures 9 and 10).

convoluted tubules, renal corpuscles, glomerulus and glomerular capsule had normal architecture.

The kidneys of the normal control mice had normal structure and the proximal and the distal

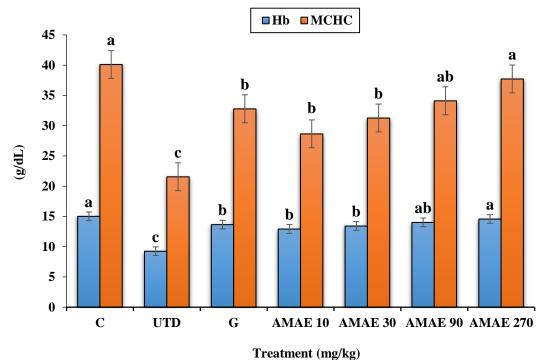

Figure 6. The levels of Hb and MCHC (g/dL) in experimental groups. C (control); UD (untreated diabetic); G (glibenclamide treated); AMAE 10 (treated diabetics with 10 mg/kg of *Achillea millefolium* aqueous extract); AMAE 30 (treated diabetics with 30 mg/kg of *Achillea millefolium* aqueous extract); AMAE 90 (treated diabetics with 90 mg/kg of *Achillea millefolium* aqueous extract); AMAE 270 (treated diabetics with 270 mg/kg of *Achillea millefolium* aqueous extract); Hb (Hemoglobin); MCHC

(mean corpuscular hemoglobin concentration); non-identical letters indicate a significant difference between the groups ($p \le 0.05$).

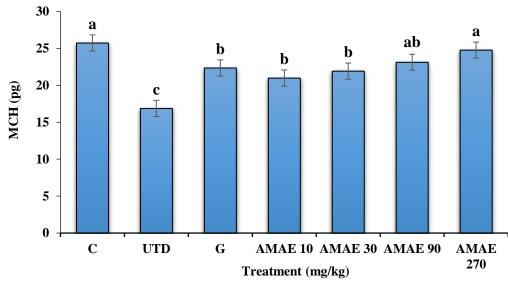

Figure 7. The levels of MCH (pg) experimental groups. C (control); UD (untreated diabetic); G (glibenclamide treated); AMAE 10 (treated diabetics with 10 mg/kg of *Achillea millefolium* aqueous extract); AMAE 30 (treated diabetics with 30 mg/kg of *Achillea millefolium* aqueous extract); AMAE 270 (treated diabetics with 270 mg/kg of *Achillea millefolium* aqueous extract); MCH (mean corpuscular hemoglobin);

non-identical letters indicate a significant difference between the groups ($p \le 0.05$).

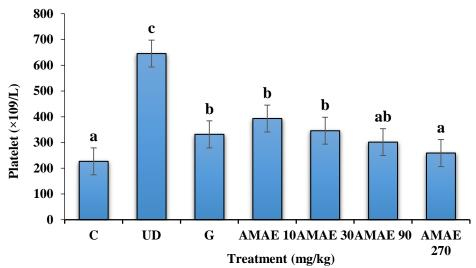

Figure 8. Platelet count in experimental groups. C (control); UD (untreated diabetic); G (glibenclamide treated); AMAE 10 (treated diabetics with 10 mg/kg of *Achillea millefolium* aqueous extract); AMAE 30 (treated diabetics with 30 mg/kg of *Achillea millefolium* aqueous extract); AMAE 90 (treated diabetics with 90 mg/kg of *Achillea millefolium* aqueous extract); AMAE 270 (treated diabetics with 270 mg/kg of *Achillea millefolium* aqueous extract); non-identical letters indicate a significant difference

between the groups ($p \le 0.05$).

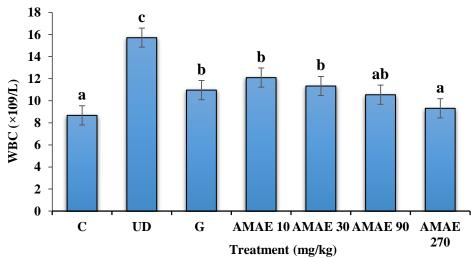

Figure 9. WBC count in experimental groups. C (control); UD (untreated diabetic); G (glibenclamide treated); AMAE 10 (treated diabetics with 10 mg/kg of *Achillea millefolium* aqueous extract); AMAE 30 (treated diabetics with 30 mg/kg of *Achillea millefolium* aqueous extract); AMAE 90 (treated diabetics with 90 mg/kg of *Achillea millefolium* aqueous extract); AMAE 270 (treated diabetics with 270 mg/kg of *Achillea millefolium* aqueous extract); WBC (white blood cell); non-identical letters indicate a significant difference between the groups ($p \le 0.05$).

Untreated mice revealed some degree of renal hypertrophy which was mainly due to the enlargement of the cortex, medullary and its subcomponents. These changes were ameliorated significantly with AMAE. The pathogenesis of renal hypertrophy can be attributed to the overproduction of oxygen-free radicals following toxic chemical administration which is expressed in response to cytokines [43-46]. Also microscopic examination of the kidneys of the treated diabetic mice with AMAE at all doses especially 270 did not show tubular necrosis with necrotic changes in the glomerular epithelium and diffused interstitial and glomerular hemorrhages. In fact, AMAE at all doses especially 270 not only did not have adverse toxic effects on the kidneys but also reduced the effects of diabetes mellitus on the kidney by reducing blood glucose levels (figure 11).

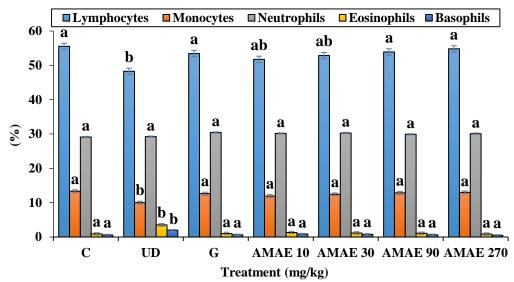

Figure 10. Lymphocyte, monocyte, neutrophil, eosinophil and basophil in experimental groups. C (control); UD (untreated diabetic); G (glibenclamide treated); AMAE 10 (treated diabetics with 10 mg/kg of *Achillea millefolium* aqueous extract); AMAE 30 (treated diabetics with 30 mg/kg of *Achillea millefolium* aqueous extract); AMAE 90 (treated diabetics with 90 mg/kg of *Achillea millefolium* aqueous extract); AMAE 270 (treated diabetics with 270 mg/kg of *Achillea millefolium* aqueous extract); non-identical letters indicate a significant difference between the groups (p≤0.05).

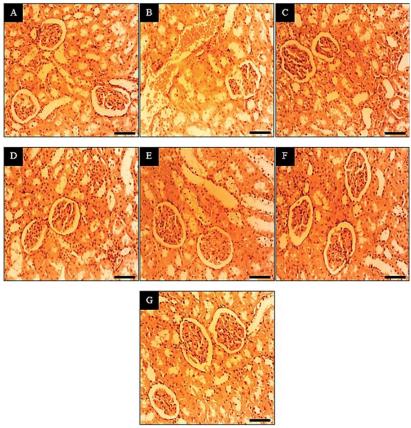

Figure 11. Longitudinal sections of kidney (scale bar for 150 µm) with Hematoxylin-Eosin staining. A: Control; B: Untreated diabetic; C: Glibenclamide treated; D: Treated diabetics with 10 mg/kg of *Achillea millefolium* aqueous extract; E: Treated diabetics with 30 mg/kg of *Achillea millefolium* aqueous extract; F: Treated diabetics with 90 mg/kg of *Achillea millefolium* aqueous extract; G: Treated diabetics with 270 mg/kg of *Achillea millefolium* aqueous extract

From the above results it could be concluded that AMAE at all doses (especially AMAE 90 and AMAE 270) exhibited significant antihyperglycemic effects similar to glibenclamide treated diabetic mice. This extract also indicated improvement in kidney histopathological and hematological parameters and might be of value in diabetes treatment. Further investigation is necessary to determine the exact phytoconstituent (s) responsible for anti-diabetic activity.

Acknowledgments

The author would like to thank the Kermanshah University of Medical Sciences for the financial support. The technical assistance of Mr. Moradi is highly appreciated.

Author contributions

The experimental procedures and manuscript preparation were carried out by Mohammad Mehdi Zangeneh.

Declaration of interest

The author declares that there is no conflict of interest. The author alone is responsible for the content of the paper.

References

- [1] Ripsin CM, Kang H, Urban RJ. Management of blood glucose in type 2 diabetes mellitus. *Am Fam Physician*. 2009; 79(1): 29-36.
- [2] Kitabchi AE, Umpierrez GE, Miles JM, Fisher JN. Hyperglycemic crises in adult patients with diabetes. *Diabetes Care*. 2009; 32(7): 1335-1343.
- [3] Le-Devehat C, Khodabandehlou T, Vimeux M. Impaired hemorheological properties in diabetic patients with lower limb arterial ischaemia. *Clin Hemorheol Microcirc*. 2001; 25(2): 43-48.
- [4] Demirtas L, Degirmenci H, Akbas EM, Ozcicek A, Timuroglu A, Gurel A, Ozcicek F. Association of hematological indicies with diabetes, impaired glucose regulation and microvascular complications of diabetes. *Int J Clin Exp Med.* 2015; 8(7): 11420–11427.
- [5] Mogensen CE, Anderson MJF. Increased kidney size and glomerular filtration rate in untreated juvenile diabetes: normalization by insulin-treatment. *Diabetologia*. 1975; 11(3): 221-224.
- [6] Christiansen JS, Gammelgaard J, Tronier B, Svendsen PA, Parving HH. Kidney function

and size in diabetes before and during initial insulin treatment. *Kidney Int.* 1982; 21(5): 683-688.

- [7] Najafi F, Goodarzi N, Zangeneh MM, Zangeneh A, Hagh-Nazari L. Antidiabtic and hepatoprotective effects of bitter fraction of *Stevia rebaudiana* alcoholic extract on streptozotocin-induced diabetic male mice. J *Rafsanjan Univ Med Sci.* 2017; 16(6): 493-504.
- [8] Shojaii A, Hashem-Dabaghian F, Goushegir A, Abdollahi-Fard M. Antidiabetic plants of Iran. Acta Medica Iranica. 2011; 49(10): 637-642.
- [9] Hagh-Nazari L, Goodarzi N, Zangeneh MM, Zamgeneh A, Tahvilin R, Moradi R. Stereological study of kidney in streptozotocin-induced diabetic mice treated with ethanolic extract of *Stevia rebaudiana* (bitter fraction). *Comp Clin Pathol.* 2017; 26(2): 455-463.
- [10] Bahrami E, Khedri MR, Zangeneh MM, Abiari M, Zangeneh A, Amiri-Paryan A, Tahvilian R, Moradi R. Effect of *Anethum* graveolens aqueous extract on blood fasting glucose and hematological parameters in diabetic male BALB/c mice. Onl J Vet Res. 2017; 21(12): 784-793.
- [11] Foroughi A, Zangeneh MM, Kazemi N, Zangeneh A. An in vitro study on antimicrobial properties of *Allium noeanum* Reut Ex Regel: an ethnomedicinal plant. *Iran J Publ Health.* 2016; 45(2): 32.
- [12] Sherkatolabbasieh H, Hagh-Nazari L, Shafiezadeh S, Goodarzi N, Zangeneh MM, Zangeneh A. Ameliorative effects of the ethanolic extract of *Allium saralicum* R.M. Fritsch on CCl4-induced nephrotoxicity in mice: a stereological examination. *Arch Biol Sci.* 2017; 69(3): 535-543.
- [13] Zangeneh MM, Najafi F, Tahvilian R, Salmani S, Haghnazari L, Zangeneh A, Moradi R. Ethnomedicinal plants: in vitro antibacterial effects of ethanolic extract of *Stevia rebaudiana. Int J Ayu Pharm Chem.* 2017; 6(1): 251-259.
- [14] Faramarzi E, Goorani S, Zangeneh MM, Zangeneh A, Amiri-Paryan A, Almasi M, Najafi F, Tahvilian R. Effect of *Punica* granatum on wound healing in male Sprague Dawley rats. Onl J Vet Res. 2017; 21(9): 543-548.
- [15] Moradi R, Hajialiani M, Zangeneh MM,

Zangeneh A, Tahvilian R, Hidaryan H, Rezaeeas N, Kohneshin A. Antibacterial properties of an Iranian ethnomedicinal plant. *Int J Ayu Pharm Chem.* 2017; 6(3): 128-137.

- [16] Zangeneh MM, Goodarzi N, Zangeneh A, Najafi F, Tahvilian R. Hypoglycemic, nephroprotective effects of aqueous extract of *Stevia rebaudiana* (sweet fraction) in streptozotocin-induced diabetic mice. J Ardabil Univ Med Sci. 2018; 17(4): 437-446.
- [17] Zangeneh MM, Goodarzi N, Zangeneh A, Tahvilian R, Najafi F. Amelioration of renal structural changes in STZ-induced diabetic mice with ethanolic extract of *Allium saralicum* R.M. Fritsch. *Comp Clin Pathol*. In press.
- [18] Akram M. Minireview on Achillea millefolium Linn. J Membr Biol. 2013; 246(9): 661-663.
- [19] Benedek B, Kopp B. Achillea millefolium L. revisited: recent findings confirm the traditional use. Wien Med Wochenschr. 2007; 157(13-14): 312-314.
- [20] Dalsenter P, Cavalcanti A, Andrade A, Araújo S, Marques M. Reproductive evaluation of aqueous crude extract of *Achillea millefolium* L. (Asteraceae) in Wistar rats. *Reprod Toxicol.* 2004; 18(6): 819-823.
- [21] Benedek B, Rothwangl-Wiltschnigg K, Rozema E, Gjoncaj N, Reznicek G, Jurenitsch J, Kopp B, Glasl S. Yarrow (*Achillea millefolium* L. s.l.): pharmaceutical quality of commercial samples. *Pharmazie*. 2008; 63(1): 23-26.
- [22] Lakshmi T, Geetha RV, Anitha R, Aravind KS. Yarrow (*Achillae millefolium* Linn.) An herbal medicinal plant with broad therapeutic use- a review. *Int J Pharm Sci Rev Res.* 2011; 9(2): 136-141.
- [23] Zolghadri Y, Fazeli M, Kooshki M, Shomali T, Karimaghayee N, Dehghani M. Achillea millefolium L. hydro-alcoholic extract protects pancreatic cells by down regulating IL- 1β and iNOS gene expression in diabetic rats. Int J Mol Cell Med. 2014; 4(4): 255-262.
- [24] Ahmed D, Kumar V, Verma A, Gupta PS, Kumar H, Dhingra V, Mishra V, Sharma M. Antidiabetic, renal/hepatic/pancreas/cardiac protective and antioxidant potential of methanol/ dichloromethane extract of *Albizzia Lebbeck* Benth. stem bark (ALEx) on streptozotocin induced diabetic rats.

Complement Altern Med. 2014; 14(2): 243-260.

- [25] Schiekofer S, Andrassy M, Chen J, Rudofsky G, Schneider J, Wendt T, Stefan N, Humpert P, Fritsche A, Stumvoll M, Schleicher E, Häring HU, Nawroth PP, Bierhaus A. Acute hyperglycemia causes intracellular formation of CML and activation of ras, p42/44 MAPK, and nuclear factor kappaB in PBMCs. *Diabetes*. 2003; 52(3): 621-633.
- [26] Weiss RB. Streptozocin: a review of its pharmacology, efficacy, and toxicity. *Cancer Treat Rep.* 1982; 66(3): 427-438.
- [27] Karunanayake EH, Baker JR, Christian RA, Hearse DJ, Mellows G. Autoradiographic study of the distribution and cellular uptake of (14C) - streptozotocin in the rat. *Diabetologia*. 1976; 12(2): 123-128.
- [28] Haluzik M, Nedvidkova J. The role of nitric oxide in the development of streptozotocininduced diabetes mellitus: experimental and clinical implications. *Physiol Res.* 2000; 49(S1): 37-42.
- [29] Chávez-Silva F, Cerón-Romero L, Arias-Durán L, Navarrete-Vázquez G, Almanza-Pérez J, Román-Ramos R, Ramírez-Ávila G, Villalobos-Molina Perea-Arango I. R. Estrada-Soto S. Antidiabetic effect of Achillea millefollium through multitarget interactions: α-glucosidases inhibition, insulin sensitization and insulin secretagogue activities. J Ethnopharmacol. 2018; 15(1): 1-7.
- [30] Mansi K, Lehham J. Effects of *Artemisia sieberi* Bessa a herba-alba on heart rate and some hematological values in normal and alloxan-induced diabetic rats. *J Basic Appl Sci.* 2008; 4(1): 57-72.
- [31] Kotharia R, Bokariya P. A comparative study of haematological parameters in type 1 diabetes mellitus patients and healthy young adolescents. *Int J Biol Med Res.* 2012; 3(4): 2429-2432.
- [32] Oyedemi SO, Adewusi EA, Aiyegoro OA, Akinpeanolu DA. Antidiabetic and hematological effect of aqueous extract of stem bark of *Afzelia africana* (Smith) on streptozocin-induced diabetic wister rats. *Asian Pac J Trop Biomed*. 2011; 1(5): 353-358.
- [33] Arun GS, Ramesh KG. Improvement of insulin sensitivity by perindopril in

spontaneously hypertensive and streptozotocin diabetic rats. *Indian J Pharmacol.* 2002; 34(3): 156-164.

- [34] Akomas SC, Okafor AI, Ijioma SN. Glucose level, haematological parameters and lipid profile in *Ficus sur* treated diabetic rats. *Compr J Agric Biol Sci.* 2014; 2(1): 5-11.
- [35] Verma N, Amresh G, Sahu PK, Mishra N, Singh AP, Rao CV. Antihyperglycemic activity, antihyperlipidemic activity, hematological effects and histopathological analysis of *Sapinus mukorossi* Ganertan fruits in streptozocin induced diabetic rats. *Asian Pac J Trop Dis.* 2012; 5(7): 518-522.
- [36] Abu-Zaiton AS. Antidiabetic activity of *Ferula asafoetida* extract in normal and alloxan induced diabetic rats. *Pak J Biol Sci.* 2010; 13(2): 97-100.
- [37] Uko EK, Erhabor O, Isaac IZ, Abdulrahaman Y, Adias TC, Sani Y, Shehu RS, Liman HM, Dalltu M, Mainastra AS. Some haematological parameters in patients with type 1 diabetes in Sokoto, north western Nigeria. J Blood Lymph. 2013; 3(1): 2165-7831.
- [38] Willams WJ, Bentler E, Erslev AJ, Lictman MA. Thrombocytosis. In: Heamatology. 3rd ed. New York: McGraw-Hill, 1983.
- [39] Edet AE, Patrick EB, Olarufemi EA. Haematological parameters of alloxaninduced diabetic rats treated with ethanol extracts and fractions of *Nauclea latifolia* leaf. *Eur Sci J.* 2013; 9(27): 203-210.
- [40] Ngogang JY. Haematinic activity of *Hibiscus cannabinus*. Afr J Biotechnol. 2005; 4(8): 833-837.

- [41] Mohammed RK, Ibrahim S, Atawodi SE, Eze ED, Suleiman JB, Malgwi IS. Antidiabetic and haematological effects of nbutanol fraction of *Alchornea cordifolia* leaf extract in streptozotocin-induced diabetic wistar rats. *Sci J Biol Sci.* 2013; 2(3): 45-53.
- [42] Mahmoud AM, Ahmed OM, Ashour MB, Abdel-Moneim A. Upregulation of PPARγ mediates the antidiabetic effects of flavonoids in high fat diet fed-streptozocin induced type 2 diabetic rats. *Int J Bioassays*. 2013; 2(5): 756-761.
- [43] Halliwell B, Gutteridge J. Oxygen toxicity, oxygen radicals, transition metals and disease. *Biochem J.* 1984; 219(1): 1-14.
- [44] Masuda Y. Learning toxicology from carbon tetrachloride-induced hepatotoxicity. *Yakugaku Zasshi*. 2006; 126(10): 885-899.
- [45] Rood AS, McGavran PD, Aanenson JW, Till JE. Stochastic estimates of exposure and cancer risk from carbon tetrachloride released to the air from the rocky flats plant. *Risk Anal.* 2001; 21(4): 675-695.
- [46] Slater TF. Free radical mechanisms in tissue injury. *Biochem J.* 1984; 222(1): 1-15.

Abbreviations

STZ: Streptozotocin; AMAE: Achillea millefolium aqueous extract; RBC: Red blood cell. Hb: Hemoglobin; PCV: Packed cell volume; MCV: Mean corpuscular volume; MCH: Mean corpuscular hemoglobin; MCHC: Mean corpuscular hemoglobin concentration; WBC: White blood cell